AC Repro I

SPOT TEST

BY MDCU 77

01



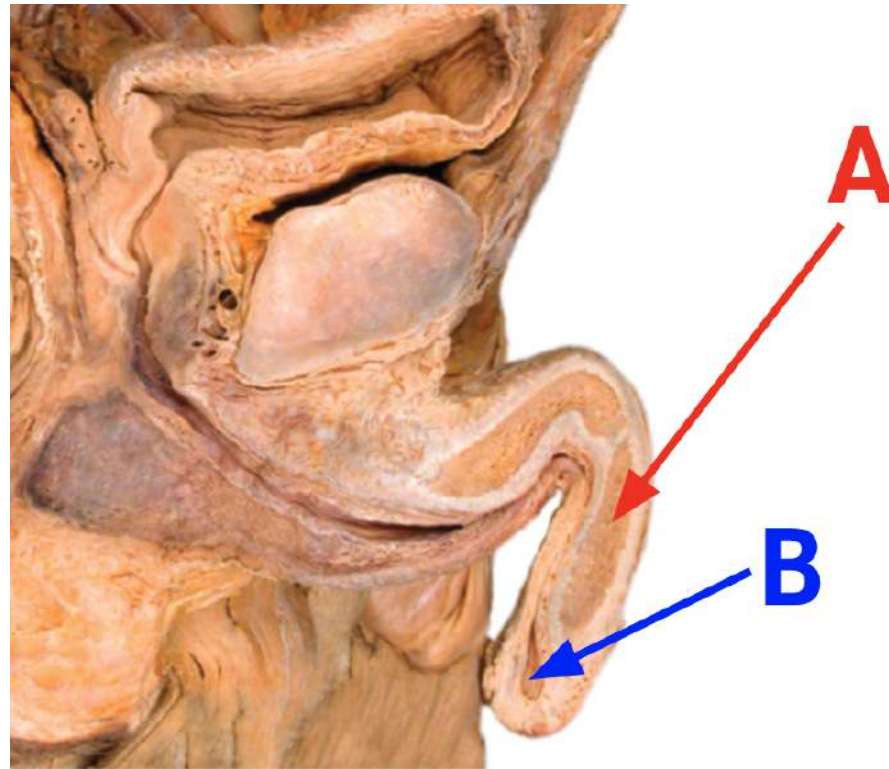

A. Identify structure A

B. Identify structure B

02



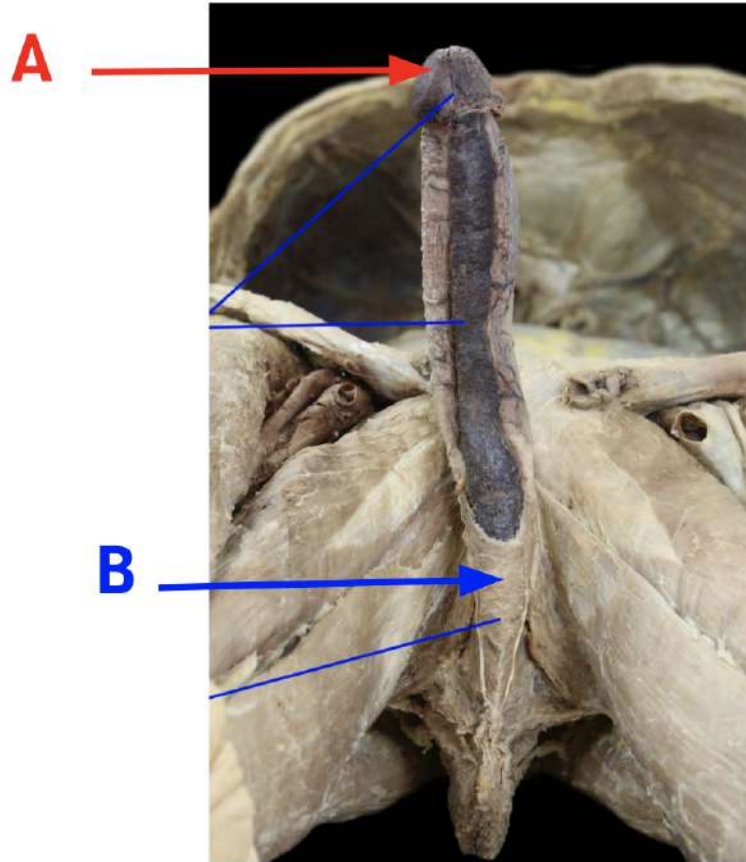

A. Identify structure A

B. Identify structure B

03



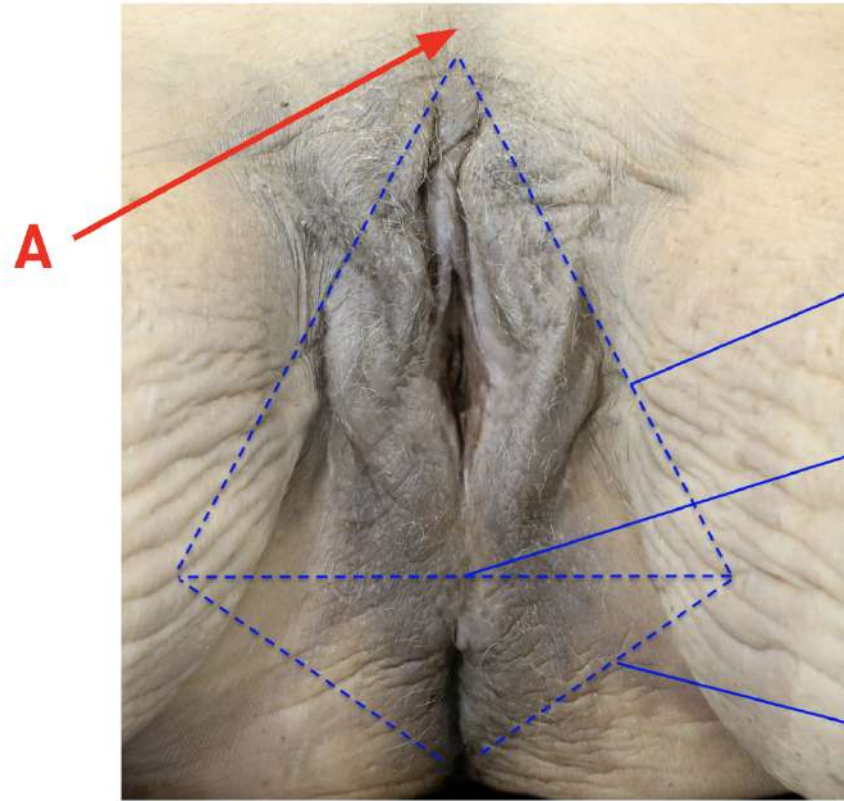

A. Identify the **area A**

B. What is the nerve that innervates skin in the **area A**?

04



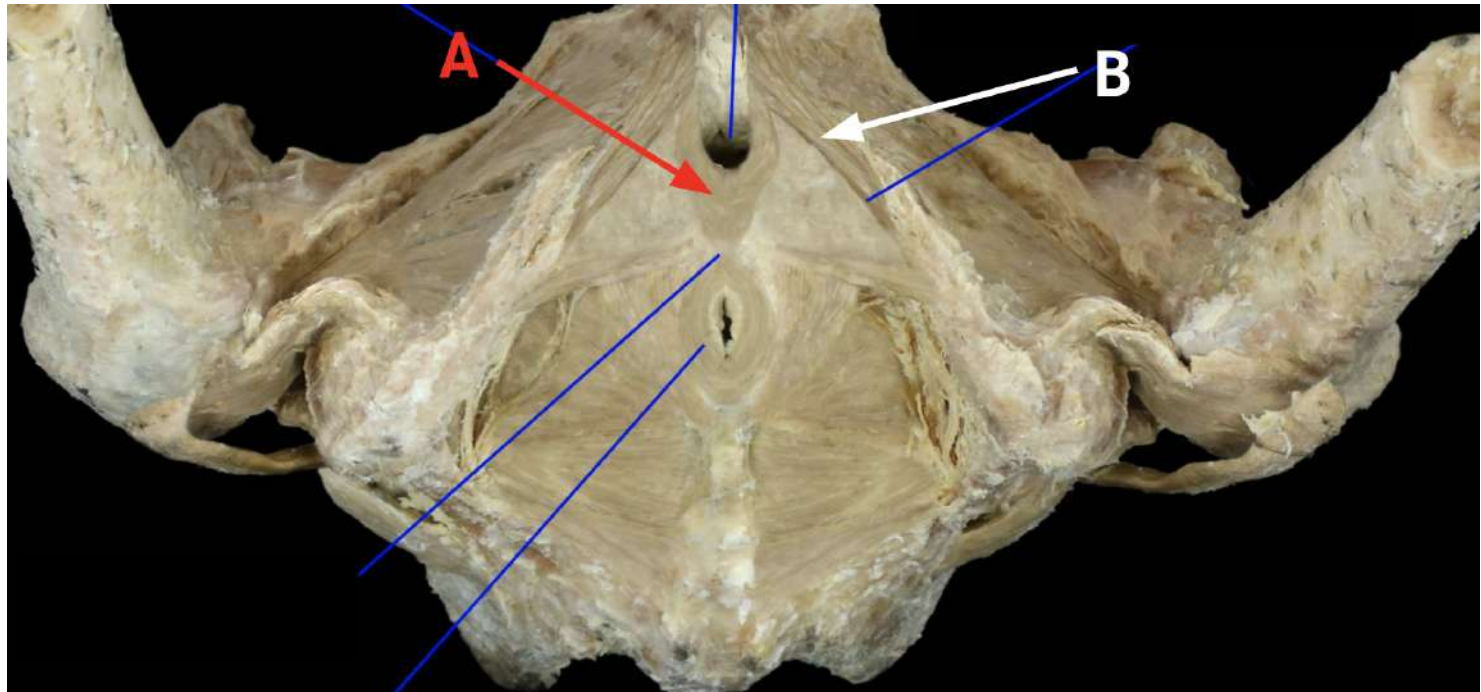

A. Identify muscle A

B. Identify muscle B

05



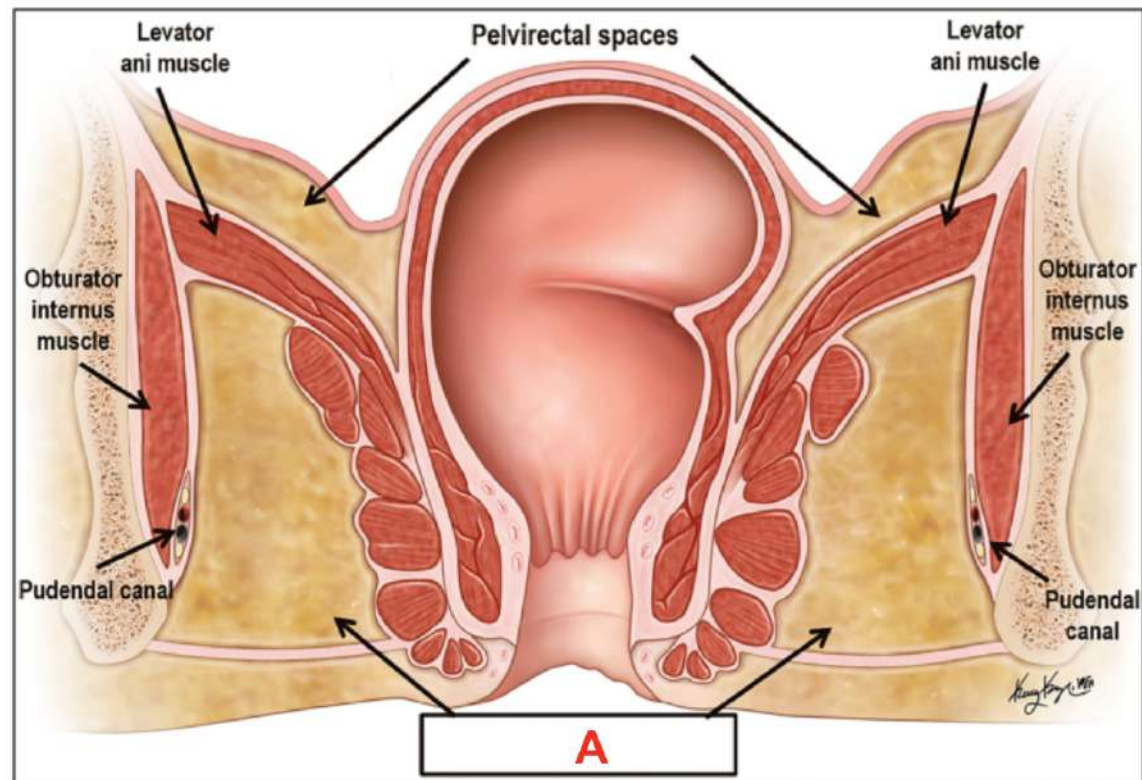

A. Identify spaces A

B. (of pelvic diaphragm)

06



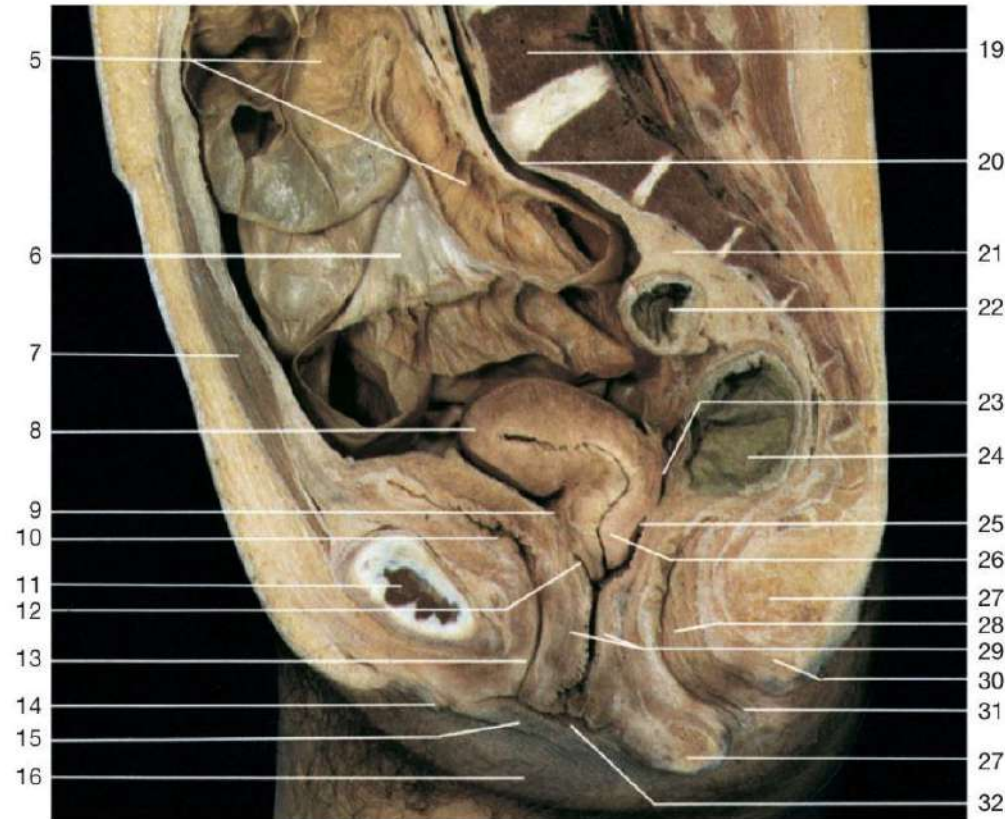

A. Identify structure 23

B. Identify structure 25

07



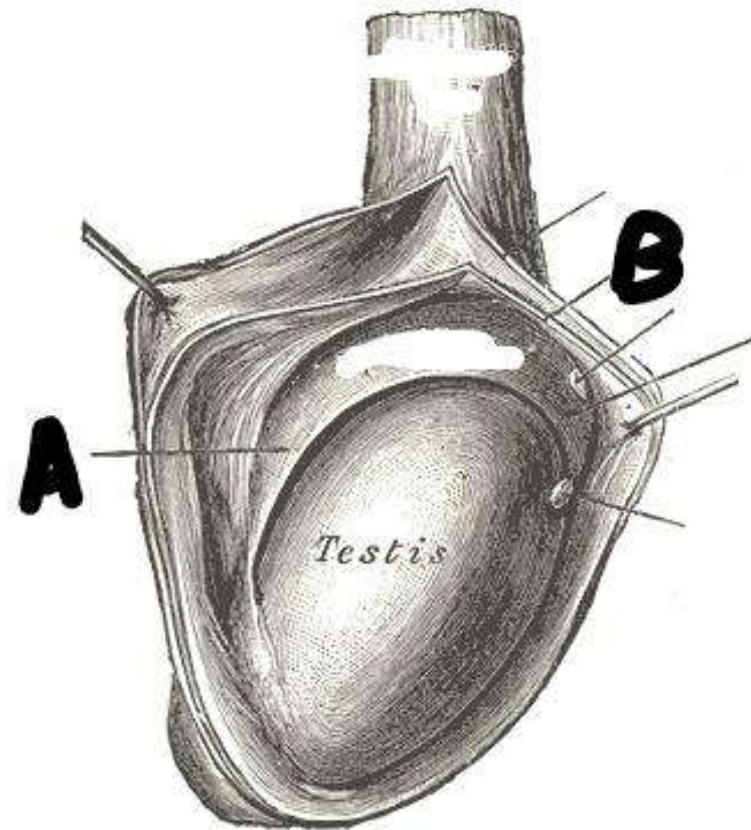

A. Identify structure A

B. Identify structure B

08



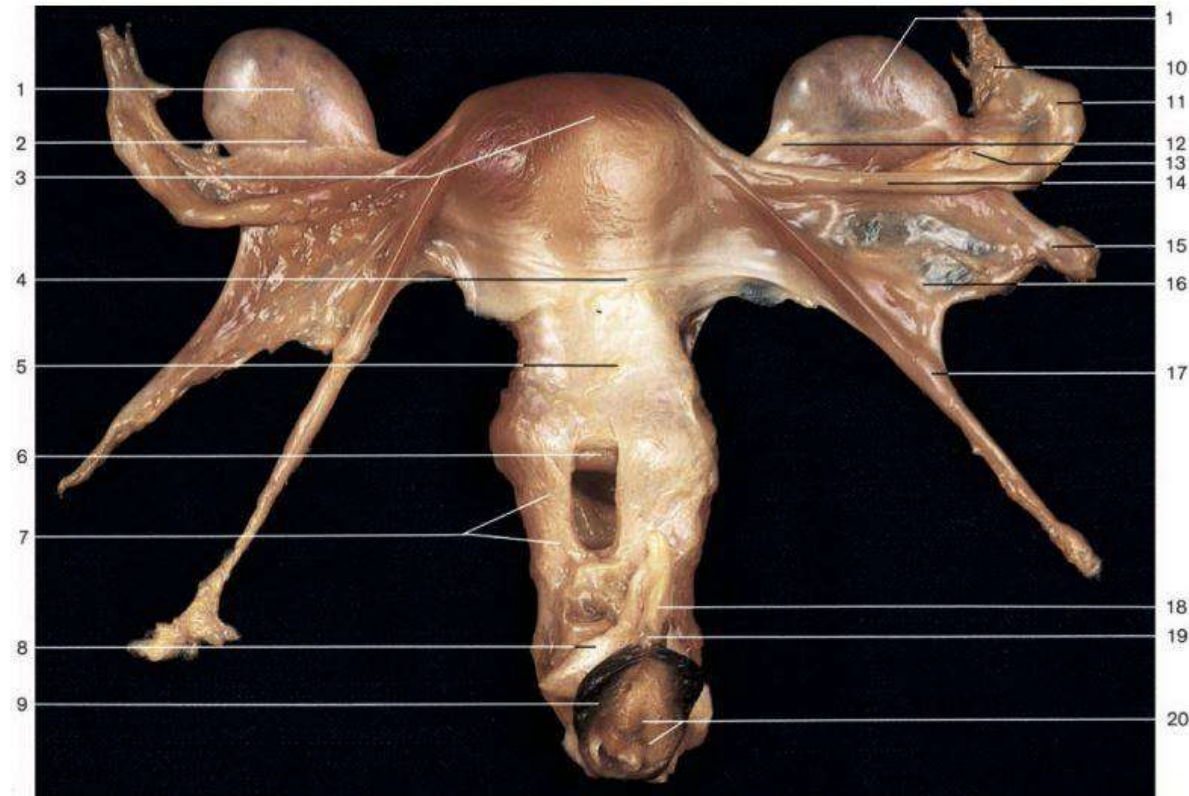

A. Identify structure 1

B. Identify structure 12

09



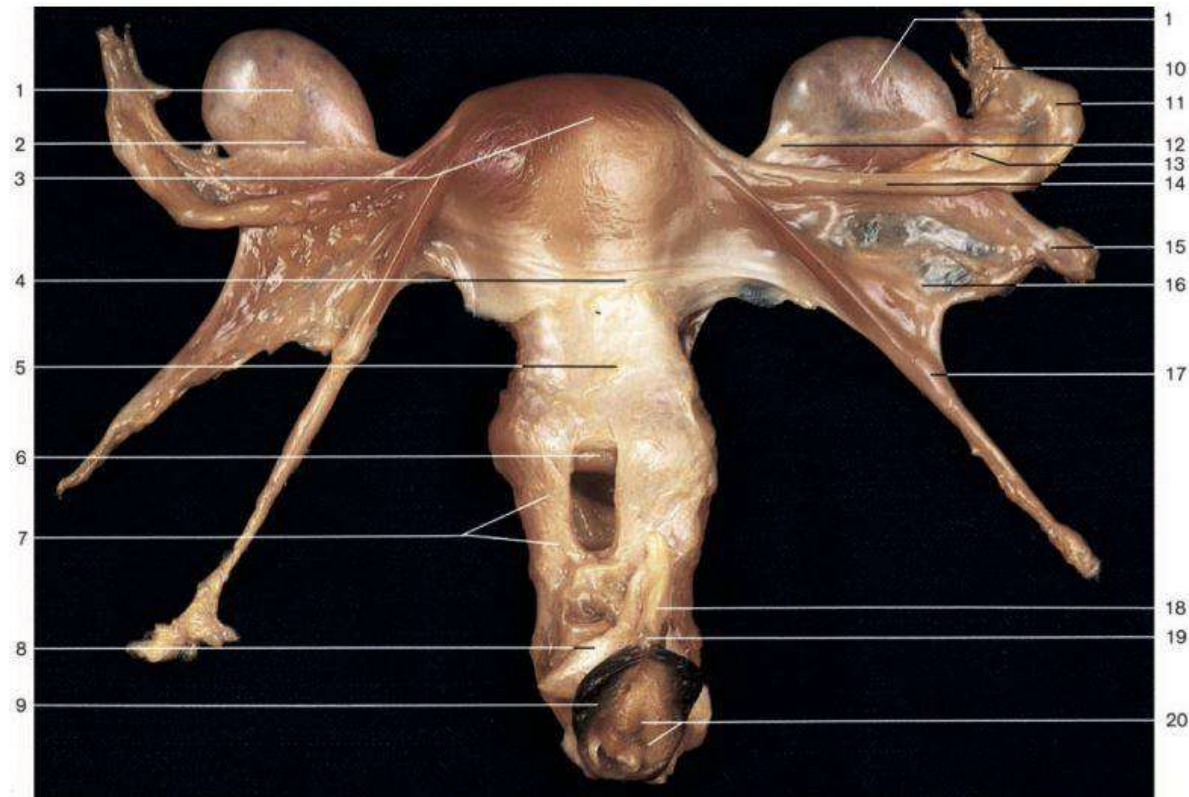

A. Identify structure 3

B. Identify structure 5

10



A. Identify structure 3

B. Identify structure 2

11



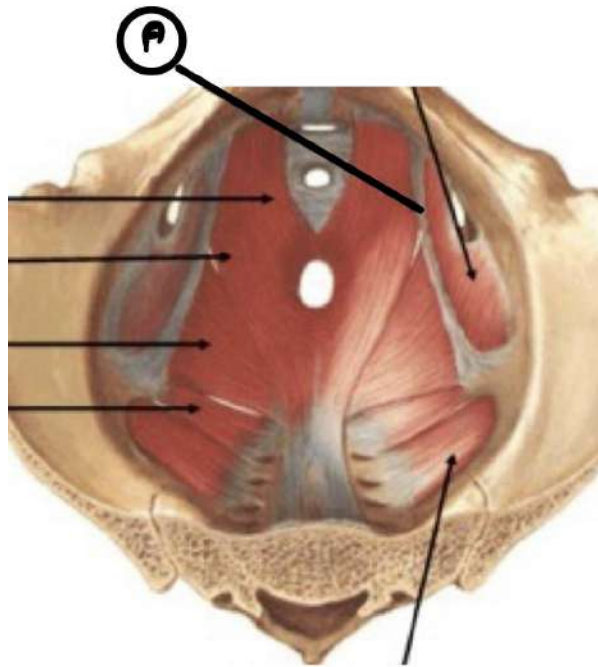

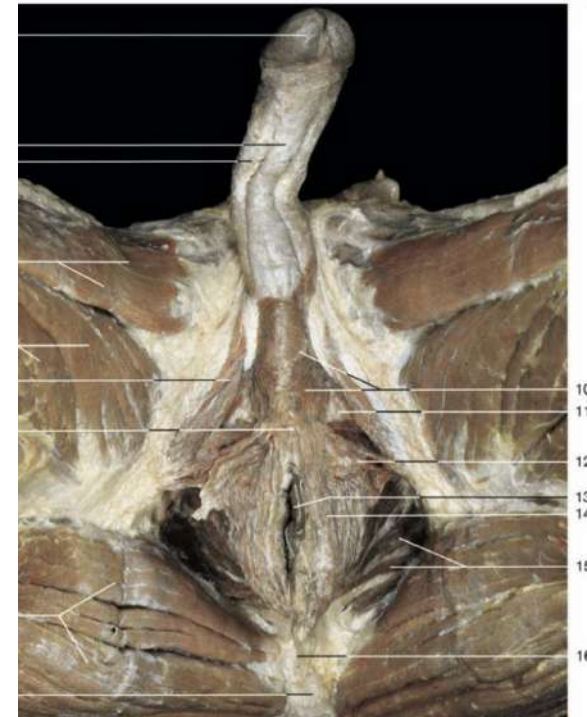

- A. Identify structure A
- B. Identify structure 15

12



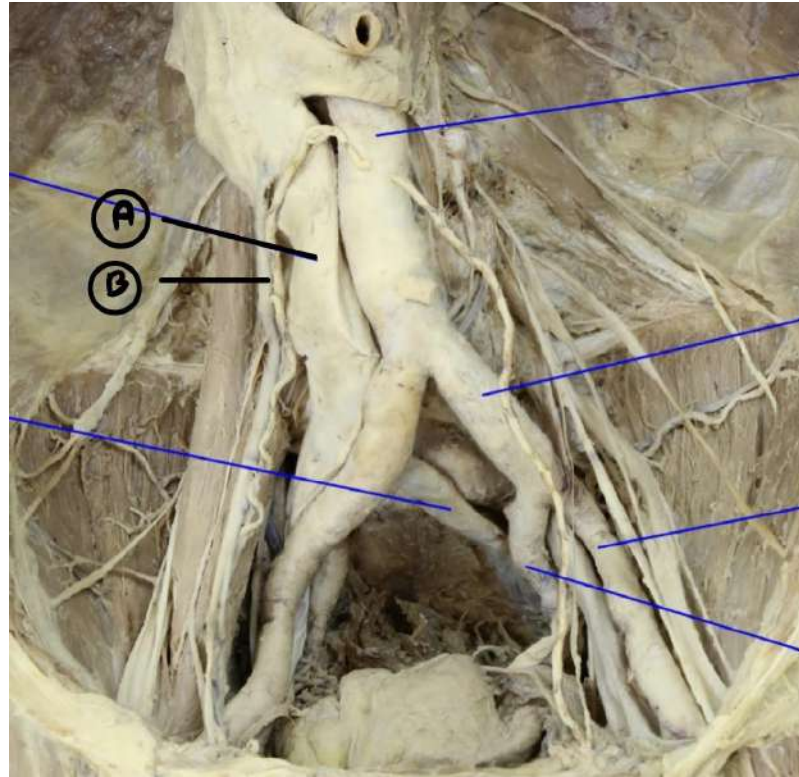

A. Identify vessel A

B. Identify vessel B

13



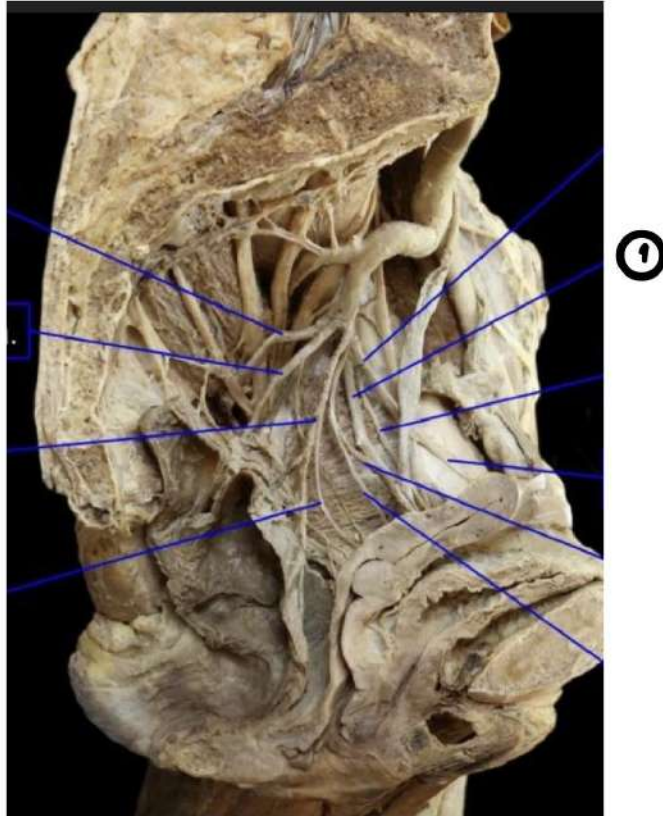

A. Identify vessel 1

B. Which muscle is supplied by vessel 1?

14



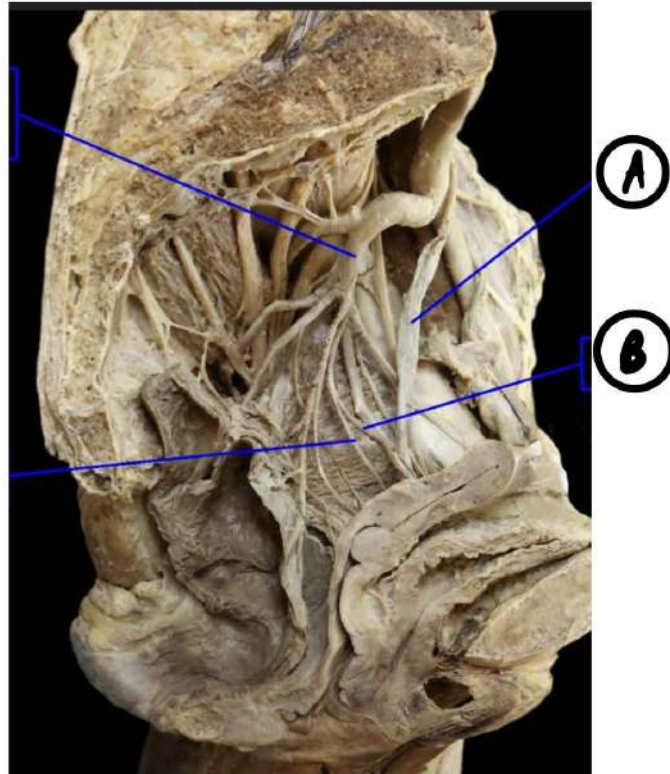

A. Identify structure A

B. Identify structure B

15



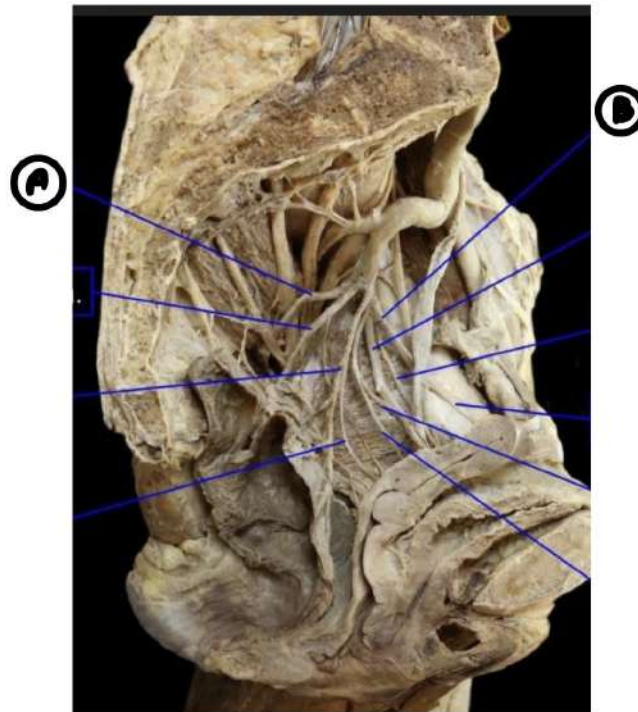

A. Identify structure A

B. Identify structure B

16



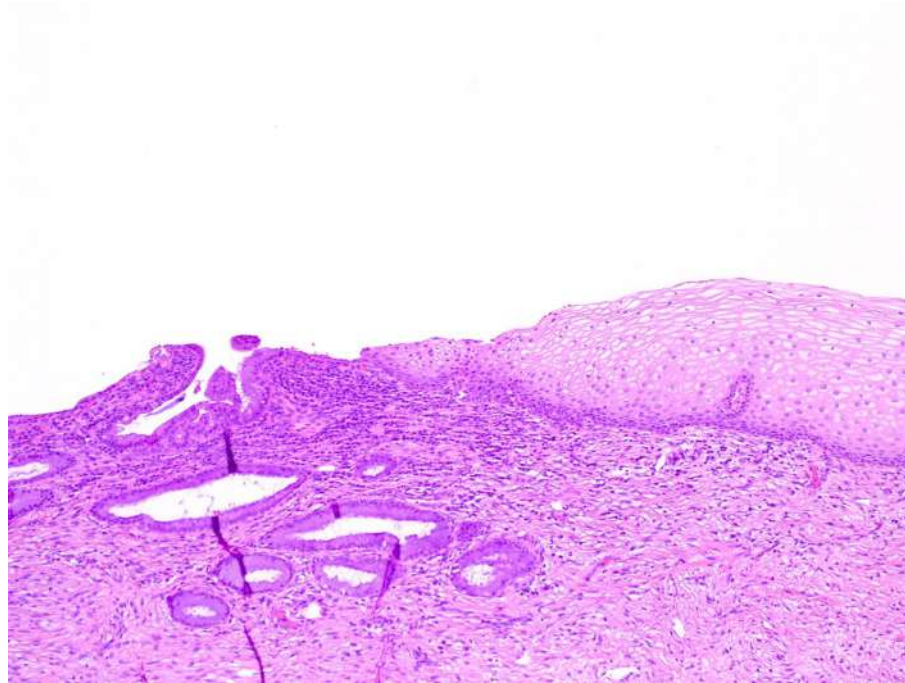

- A. Identify this structure as a whole
- B. Tell its function

17



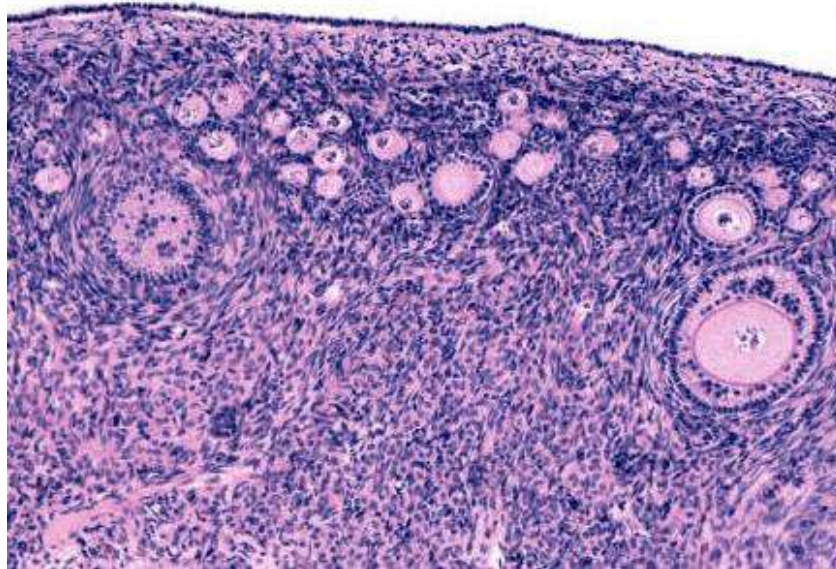

A. Identify this structure

B. Tell 2 of its functions

18



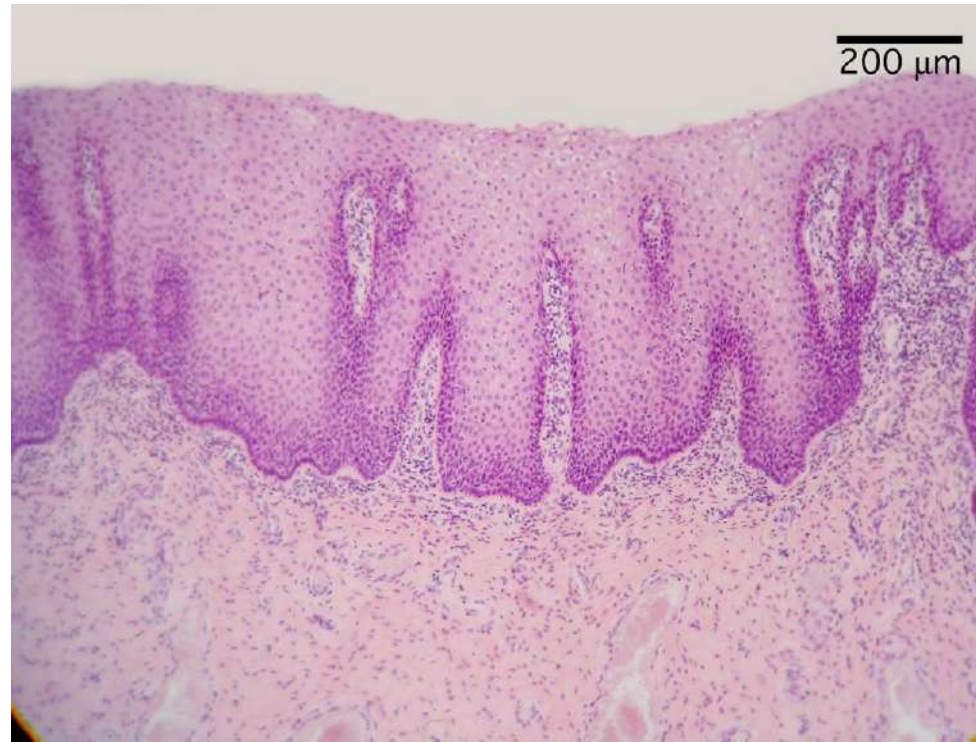

A. Identify this structure

B. Please give 2 reasons

19



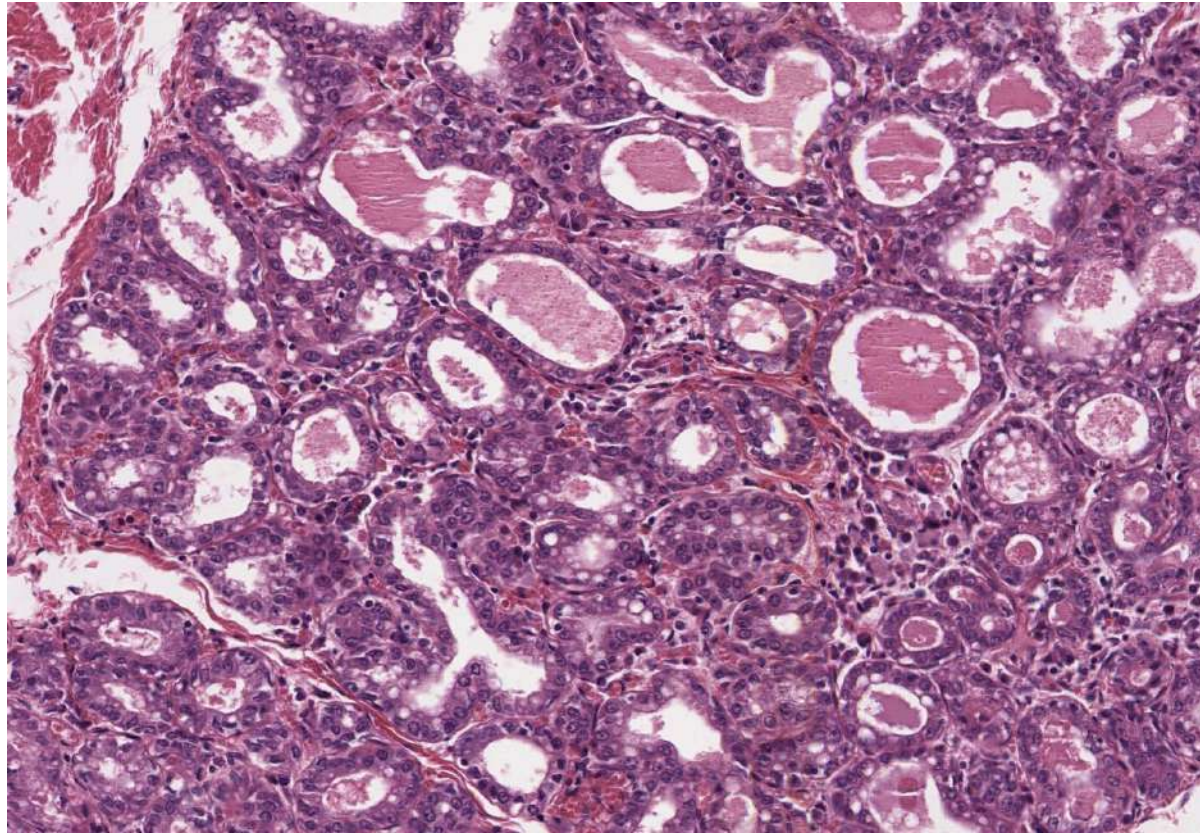

A. Identify this structure (be specific)

B. Please give 2 reasons

20



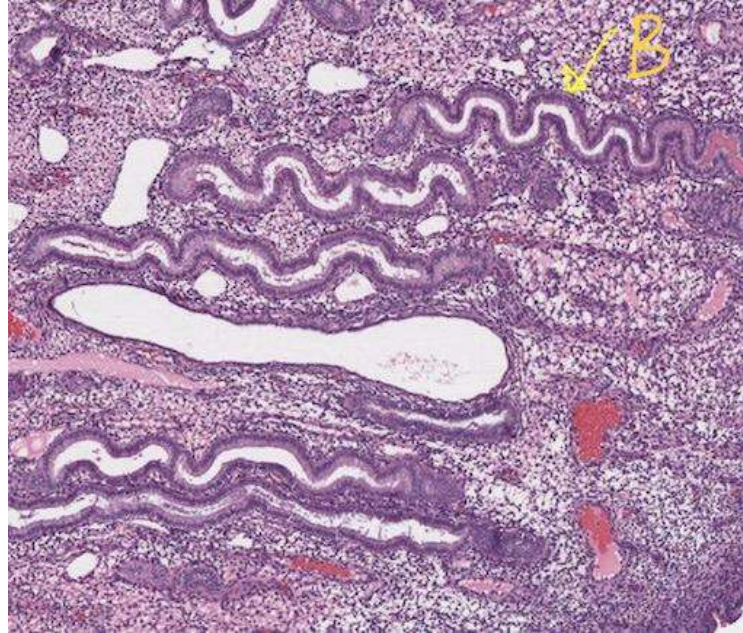

A. Identify this organ

B. Identify structure B

21



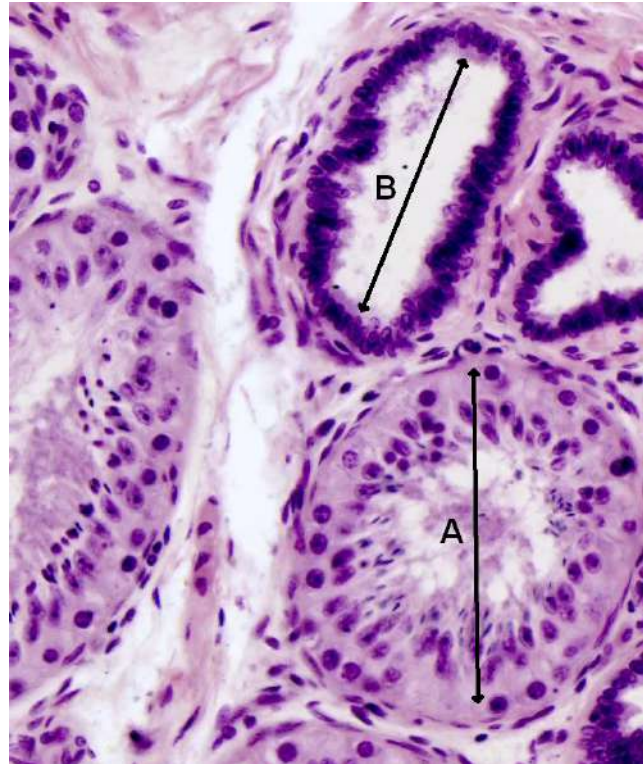

A. Identify structure A

B. Identify structure B

22



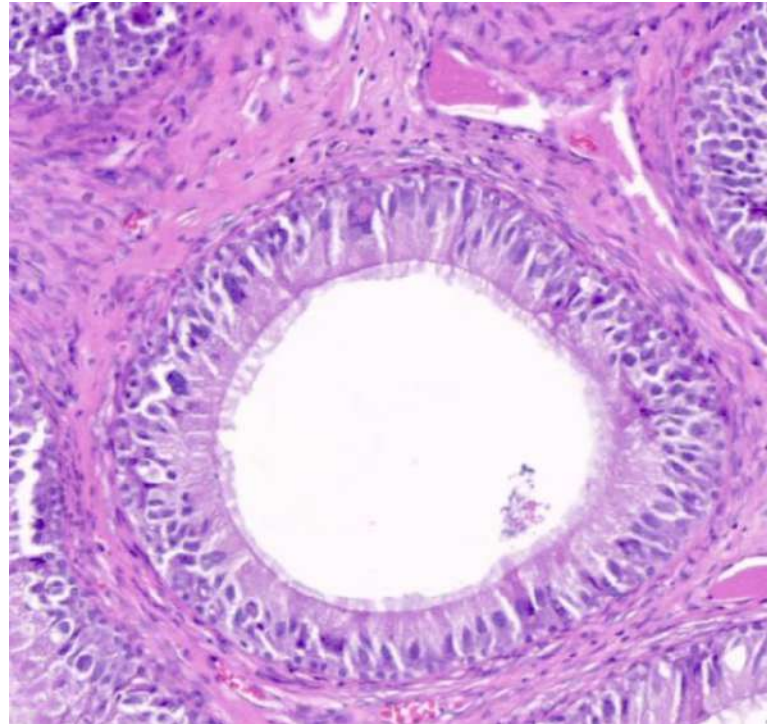

A. Identify this tissue

B. Tell 2 reasons why

23



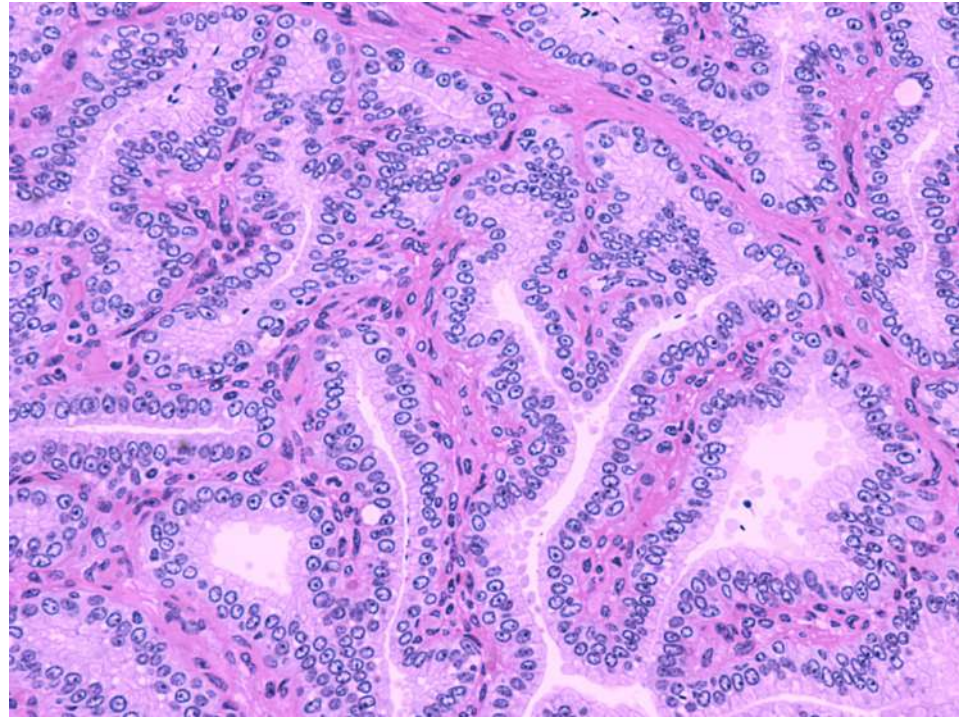

A. Identify this tissue

B. Name a component of the luminal fluid

24



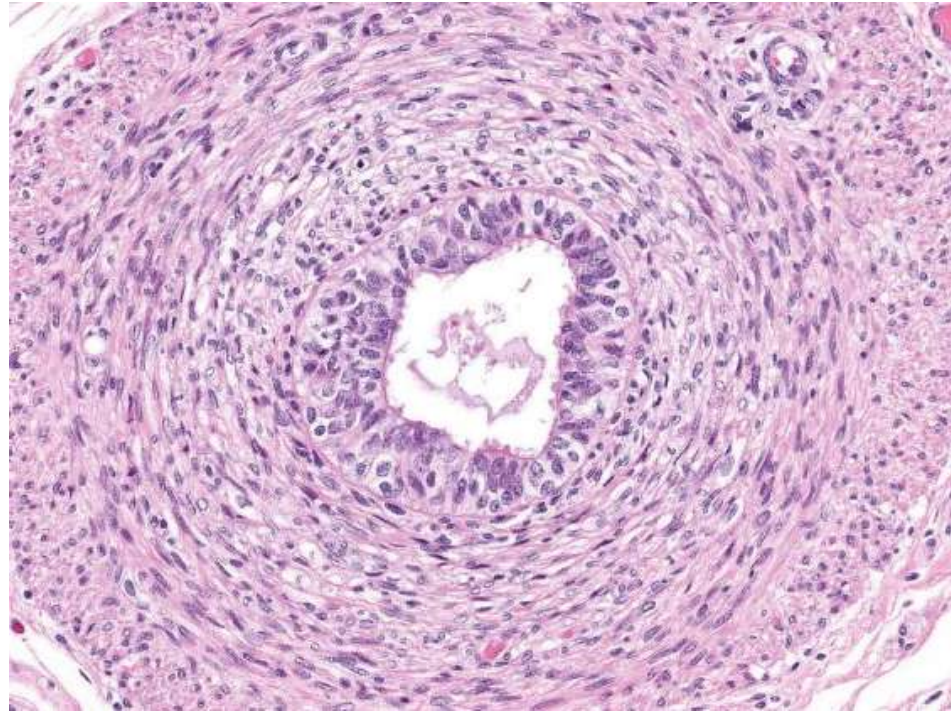

- A. Identify this tissue
- B. Tell its clinical significance

25



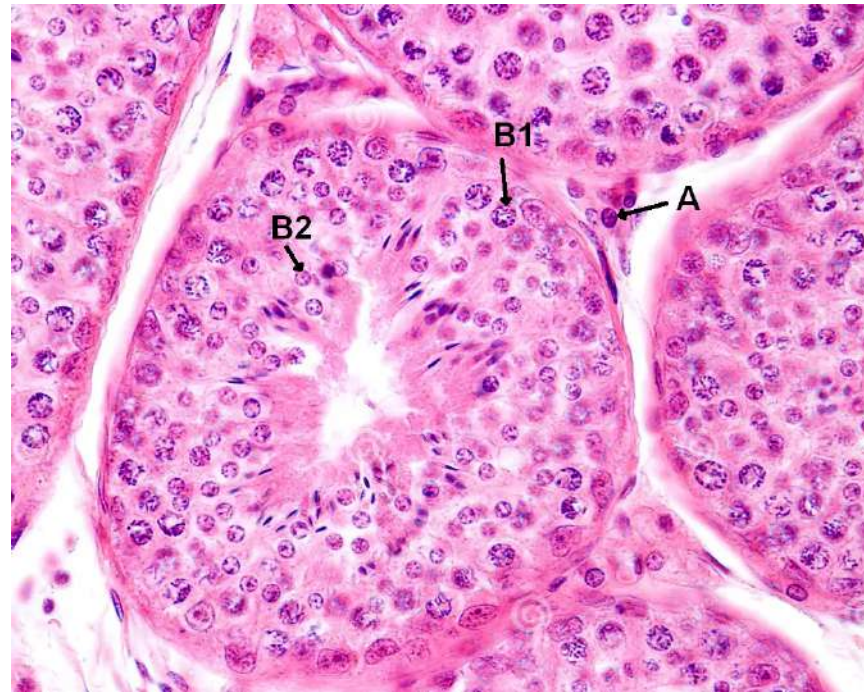

A. Identify cell A

B. (True/False) the number of chromatids in cell B1 is equal to cell B2